

IJAYUSH

International Journal of AYUSH
AYURVEDA, YOGA, UNANI, SIDDHA AND HOMEOPATHY
http://internationaljournal.org.in/journal/index.php/ijayush/

International Journal Panacea Research library ISSN: 2349 7025

Original Research Article

Volume 13 Issue 2

Feb 2024

HOMEOPATHIC INTERVENTIONS IN MULTIPLE SCLEROSIS

Dr Bhavneet Kaur

Senior Mentor, Dr Batra's Positive Health Clinic Pvt. Ltd., Chandigarh, Punjab, India

Email id: drbhavneet.kaur@drbatras.com

Abstract

Multiple Sclerosis (MS) is a prevalent neurological disorder worldwide, impacting individuals of all ages. The World Health Organization reports a rising incidence of MS. Conventional treatments involve lifelong medications with variable success and potential side effects. This abstract delves into the potential benefits of homeopathic intervention. A case study of a 2-year-old diagnosed with MS illustrates significant improvement within 15 days, highlighting the potential of homeopathy as an alternative and effective approach, especially in cases where conventional treatment recommends a lifetime use of steroids with no guaranteed cure, posing financial challenges. Seeking an alternative, the family turned to homeopathy at Dr. Batra's free clinic. The progress of the patient was nothing short of miraculous, evident in the radiant smile observed during the second follow-up—a truly gratifying and uplifting outcome. The case emphasizes potential of homeopathy as an effective and holistic approach in managing MS, offering hope and relief, even in pediatric cases.

Keywords:

Multiple Sclerosis, homeopath, holistic approach, MS

Introduction

Multiple Sclerosis is a chronic autoimmune disease affecting the central nervous system, characterized by the immune system mistakenly attacking the protective covering of nerve fibers. The exact cause of MS is still not fully understood, but it is believed to involve a combination of genetic, environmental, and immunological factors. This ailment often manifests in a variety of signs and symptoms, including diminishing vision, numbness in limbs, severe itching, burning sensations, and twitching pain, especially during certain movements. If left untreated, MS can lead to complications such as mobility issues, cognitive impairment, and challenges in daily functioning. Conventional treatments for Multiple Sclerosis (MS) primarily focus on managing symptoms and slowing down the progression of the disease. Immunomodulatory drugs, corticosteroids, and physical therapy are commonly prescribed to alleviate symptoms, reduce inflammation, and enhance overall quality of life. These interventions aim to modify the immune response and provide relief from specific MSrelated challenges. In contrast, homeopathic treatments offer an alternative approach that emphasizes the holistic well-being of the individual. Homeopathy for MS focuses on addressing the underlying causes and triggers, aiming to stimulate the body's natural healing mechanisms.

While conventional treatments provide symptomatic relief and aim to slow down disease progression, homeopathic approaches focus on enhancing the overall vitality of the individual. A combination of these treatment modalities, offer a comprehensive strategy for managing Multiple Sclerosis, catering to both symptom relief and the promotion of long-term well-being.

Case Profile

The patient sought assistance at Dr Batra's free clinic with a pre-diagnosis, presenting a 6 years old male child experiencing severe pains, electric shock-like twitching along the spine and during neck movements, numbness in peripheral extremities, and itching on skin lesions. Hailing from a labor-class background and unable to afford extensive treatment, the parents were devastated upon being told their child required lifelong steroid use with guaranteed deterioration. Offering empathy and understanding, we took a detailed case and,

within the initial 15 days of treatment, witnessed remarkable improvement in the skin condition of the child's hands. Pain and numbness in the limbs also showed considerable improvement, although occasional electric-like pains during spine and neck movement persisted, albeit with reduced intensity. The progress of the patient was nothing short of miraculous, evident in the radiant smile observed during the second follow-up—a truly gratifying and uplifting outcome.

Physical Generals

Diet	Non-veg / irregular
Appetite	Loss
Desire	Salty
Aversion	Milk
Thermal Reaction	Hot
Thirst	Increased
Stools	Unsatisfactory stool and sometimes diarrhoea
Urine	Normal
Perspiration	Profuse and non-offensive
Sleep	Disturbed
Dreams	Ghosts wakes up with a shock

Examination

Auspitz sign negative

Visible scales on examination.

Glossy skin appearance with irregular margins.

Mental Generals -

- Enjoys coloring activities
- Resists taking baths, requiring parental intervention
- Shows a keen interest in playing with toy cars

- Tends to break toys rapidly
- Demonstrates a persistent effort to reassemble broken toys
- Displays obstinacy, particularly regarding food and toy preferences

Past History

Recurrent cold cough on weather change

Family History

Grandfather - DM.

Case analysis

Repertorial totality

Repertory used	Rubrics selected			
Synthesis	EXTREMITIES - ITCHING- Hands - Back of hands			
Repertory	 SKIN-ITCHING - bed agg; in 			
	 EXTREMITIES HEAT- Hands - Palms 			
	EXTREMITIES - HEAT-Feet-Soles			
	 SKIN-ITCHING- warm; becoming- agg. 			
	PERSPIRATION - ODOR - garlic			
	 SLEEP-DISTURBED - noise; by the slightest 			
	- BACK PAIN-Spine - drawing pain			

Repertory screenshot

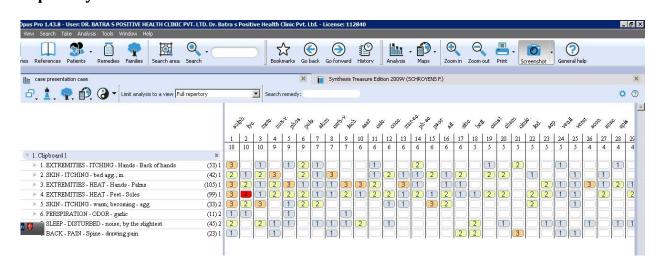

Selection of Remedy

Remedy	Reasons	
Constitutional	Sulphur 200 - 2 doses	
Acute	Ant crudum 30 BD	
	Thick horny hard honey clouted scabs in eczema,	
	Itching aggravated by warmth of bed	
	Scaly pustular eruptions with burning and itching esp at night.	

Miasmatic approach

Symptoms		Sycosis	Syphilis	Tubercular
Extremities - Itching - Hands				
Skin - Itching - Bed agg; in				
Extremities Heat - Hands - Palms				
Extremities Heat - Feet - Soles				
Skin - Itching - Warm; becoming - agg				
Perspiration - Odor - Garlic		X		
Sleep - Disturbed - Noise; by the slightest				
Back Pain - Spine - Drawing pain				
Thick horny hard honey clouted scabs				
Scaly pustular eruptions with burning and itching, especially at night		X		

Miasmatic predominance: Psora

Materials and Methods

Synthesis repertory was used for repertorization

Results

Timeframe	Follow up Outcome	
Initial Visit (Pre- diagnosis)	Severe pains, electric shock-like twitching, numbness, and itching reported. Pre-diagnosis.	
Initial 15 Days of Treatment	Significant improvement in hands' skin condition, reduced pain, and improved numbness.	
Second Follow-up	Occasional electric-like pains persisted, but with reduced intensity. Radiant smile observed.	

Mention month wise followup progress

MONTHS	PROGRESS	PRESCRIPTION
1 st month	Significant improvement in itching and flaking compared to before	Ant crudum 30 BD
	The child appears calm and is often seen smiling	
	Enjoying more restful nights of sleep now	
2 nd month	Absence of itching and flaking, indicating a positive change	Ant crudum 30 BD
	Neck twitching and movements also was better	
	Stable neck	
	Hands are completely fine, suggesting improved overall condition	
	The child exhibited happiness and high levels of activity throughout the day	

Discussion & Conclusion

The presented case of a 6-year-old male child experiencing severe pains, electric shock-like twitching, numbness, and itching led to a pre-diagnosis that left the parents in despair, facing the prospect of lifelong steroid use with guaranteed deterioration. Seeking an alternative, the family turned to Dr. Batra's free clinic, where homeopathic intervention was initiated.

The symptoms, including extremities itching, skin eruptions, and disturbed sleep, were analyzed through a miasmatic approach, primarily indicating a Psoric predominance. The prescribed homeopathic remedies were tailored to address the unique symptom profile and miasmatic characteristics of the patient.

Within the initial 15 days of treatment, a miraculous improvement was observed. The child's hands' skin condition significantly improved, and there was a notable reduction in pain and numbness. Although occasional electric-like pains persisted, their intensity was considerably less. The second follow-up revealed a radiant smile, signifying a positive and uplifting outcome.

This case underscores the potential of homeopathy in providing holistic and effective solutions, especially in challenging cases where conventional approaches may pose limitations. The tailored homeopathic treatment not only alleviated the presenting symptoms but also contributed to an overall improvement in the patient's well-being. The positive response observed in this case highlights the importance of individualized homeopathic care, emphasizing the patient's unique symptomatology and miasmatic characteristics. This case serves as a testament to the efficacy of homeopathy in addressing complex health conditions and improving the quality of life for the patient.

The transformation

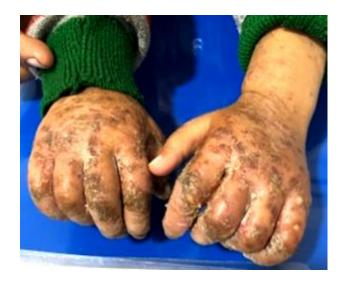

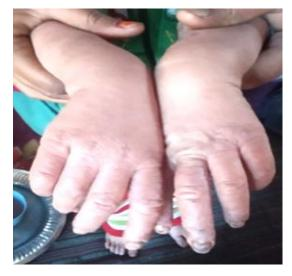

Acknowledgments

I extend my gratitude to the entire Dr. Batra's team for their invaluable support both personally and professionally throughout this case study. Special thanks to Dr. Mukesh Batra, the founder, and MD Dr. Akshay Batra for their support. I appreciate CEO Mr. Sanjoy Mukerji for his guidance, and Dr. Bindu Sharma for constant mentoring. Thanks to the Punjab teams at Dr. Batra's

References

World Health Organization. (2021). Neurological Disorders: Public Health Challenges. https://www.who.int/mental-health/neurology/chapter-14-ms.pdf