

IJAYUSH

International Journal of AYUSH
AYURVEDA, YOGA, UNANI, SIDDHA AND HOMEOPATHY
http://internationaljournal.org.in/journal/index.php/ijayush/

International Journal Panacea Research library ISSN: 2349 7025

Original Research Article

Volume 13 Issue 1

Jan 2024

VERRUCA VULGARIS TREATED BY INDIVIDUALIZED HOMOEOPATHIC MEDICINE- A CASE REPORT

Gayatri Nimbhore¹, Vishal Nimbhore²

¹Associate Professor of Dept. of Organon of Medicine, Motiwala (National) Homoeopathic College and Hospital, Nashik Maharashtra, India.

²Associate Professor of Dept. of Repertory, Motiwala (National) Homoeopathic College and Hospital, Nashik Maharashtra, India.

Corresponding Author's Email ID: barigayatri1@gmail.com

ABSTRACT:

Common warts (verruca vulgaris) are the growth of skin resulting from human papillomavirus infection. Overall prevalence is known to be around 7-10% of the population. These may be single, multiple, smooth, or cauliflower-like are generally treated by applying medicine externally or surgical excision procedure. It is essential to get rid of the disease as soon as possible because the affected person suffers from cosmetic disfigurement with pain and remains as a potent source of transmission to others leading patients to go for drastic measures such as cauterisation and various oils and ointments costing them a huge sum, homoeopathic drugs, on the other hand are cost effective and easy to take having no side effect and many articles have shown the efficacy of individualised homoeopathic medicines in the treatment of warts. This case, treated with individualized homeopathic medicine over a period of 4 months, shows significant improvement, which is evident from the photographs. Method: A case of Verruca vulgaris is done according to the HOM-CASE guidelines with intervention of individualised Homoeopathic medicine Caustcum in ultra dilution. Result: The Verruca vulgaris removed completely without any adverse events. The outcome was assessed by Monarch Inventory (Improved version of the modified Naranjo criteria for Homoeopathy) along with the photographs.

KEYWORDS: Wart, Homoeopathy, Individualization, Causticum.

INTRODUCTION:

Warts are skin growths caused by Human Papilloma Virus (HPV) infection. The clinical picture of cutaneous warts differs by specific location on the body. There are more than 100 types of HPV classified based on the type of virus, mode of entry, and immune status of host. The clinical disease depends on the type of HPV causing the same. Non-genital warts are most frequent in children and young adults (up to 10%), and are transmitted through direct skin-to skin contact and autoinoculation. Verruca vulgaris, palmoplantar warts, verruca plana, filiform warts, epidermodysplasia verruciformis, and anogenital warts are some of the known types of warts.[1] Verruca vulgaris (the most common type) are usually asymptomatic, single or multiple, circumscribed, and firm papules with verrucous (hyperkeratotic) dry and stippled surface. Approximately, 60% of common warts resolve spontaneously [2] Verruca plana (plane warts) are multiple, slightly elevated with flat smooth papules. The lesions are skin colored or darker and may have an erythematous halo. Lesions may be arranged linearly (Pseudo Koebner's Phenomenon) due to autoinoculation. They are mostly seen on the face and dorsa of the hands.^[1] Filiform warts are asymptomatic, thin elongated, and firm projections arising from a horny base. They occur most frequently on the face (inoculation by shaving) and scalp.[1] Various types of treatment procedures are available for removing warts. Some of these are - (a) applying salicylic acid, liquid nitrogen, and podophyllin (b) loop electrosurgical excision procedure (c) CO2 laser surgery d) interferon injections.[3] In homeopathic system, warts are classified under one-sided disease, i.e diseases which have very few expressions in terms of symptoms. Under this, it is further categorized under external-local maladies [4] Chronic diseases are classified into three main categories of miasms, namely, psora (itch), sycosis (condyloma), and syphilis (chancre or bubo). Warts come under sycosis miasm.[5,6]

CASE PRESENTATION:

A 28-year-old male patient came with complaints of a single warty growth on the left index finger for 1 month. On examination, projections that exhibit quick proliferation are seen and painless. In past history, he suffered from chicken pox at 5 years of age.

Family history: Father also had the same traits, like projection on the trunk, face, and hands.

41

Physical Generals: Appetite was good, he could not tolerate hunger, and he took water while eating. he had a desire for fatty food and salty things. Always suffers from constipation and passes stool at a 2-3-day interval. His thirst was moderate.

Mind: He was very irritable. he was sensitive to both heat and cold.

Analysis of the Case:

With the help of characteristic mental and physical symptoms, we formed the totality of symptoms. This totality of symptoms helped us choose a medicine by considering the patient as a whole. After forming the totality,repertorization [Table-1] was done with the help of synthesis 9.1 version and the final selection was done after consulting with Materia Medica and the patient was prescribed Causticum 200/2d, OD , and was instructed to take it once in the early morning in an empty stomach , followed by a placebo for the next 14 days and after 1 month of medication, his wart completely fell off within 3 months [Table 2].

Table 1: Repertorisation Chart: (Kent Repertory was used as case has many generalsymptoms and Particular symptoms).

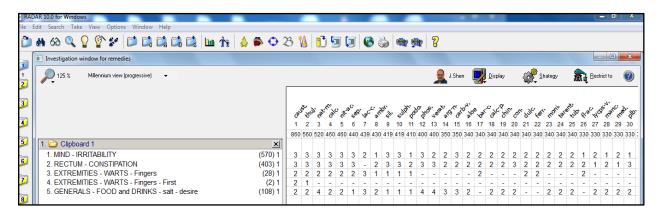

MIASMATIC ANALYSIS

Miasmatic analysis of all the symptoms considered for totality was done using Dr R.P Patel's Chronic Miasms in homoeopathy and their cure, and the predominant Miasm was Psora and Sycosis. [7] [8]

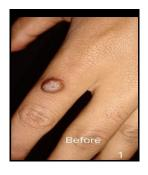

1st VISIT 19/01/2023

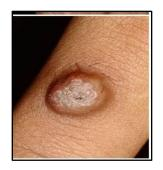

2nd VISIT 1/02/2023

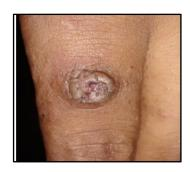

3rd VISIT 16/02/2023

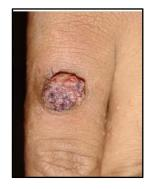

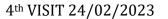

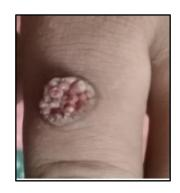

5th VISIT 09/03/2023

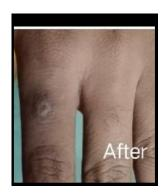

6th VISIT 02/04/2023

Table-2 Timeline and Follow up of the Patient

Date	Presenting Complaint	Medicine
First visit	A single warty growth on left index finger for 1	Causticum 200 OD X 2
19.01.23	month.On examination frond-like projections that	days.
	exhibit quickproliferation are seen and painless.	Placebo for 15 days.
Second visit	No change in warty growth	Causticum 200 OD X 2
01.02.23		days Placebo for 15 days.
Third visit	Started to appear like opening the warty growth	Causticum 200 OD X 2
16.02.23		days
		Placebo for 15 days.
Fourth visit	Looks like it has opened up fully	Causticum 200 OD X 2
24.02.23		days
		Placebo for 15 days
Fifth visit	Started to become dry	Placebo for 15 days
09.03.23		
Sixth visit	After 1 month warty growth had completely fallen	Placebo for 15 days
02.04.23	off from the site	

Table :3 Monarch Inventory (Improved version of the modified Naranjo criteria for Homoeopathy) [9]

No.	Question	Yes	No	Not sure or NA	SCORE
1.	Was there an improvement in the main symptom or condition for which the homeopathic medicine was prescribed?	Yes			+2
2	Did the clinical improvement occur within a plausible timeframe relative to the drug intake?	Yes			+1
3	Was there an initial aggravation of symptoms?		No		0
4	Did the effect encompass more than the main symptom or condition, i.e., were other symptoms ultimately improved or changed?	Yes			+1
5	Did overall well-being improve?	Yes			+1
6 A	Direction of cure: did some symptoms improve in the opposite order of the development of symptoms of the disease?		No		0
6B	Direction of cure: did at least two of the following aspects apply to the order of improvement of symptoms: • from organs of more importance to those of less importance? • from deeper to more superficial aspects of the individual? • from the top downward?		No		0
7	Did "old symptoms" (non-seasonal and non-cyclical symptoms that were previously thought to have resolved) reappear temporarily during the course of improvement?		No		0
8	Are there alternate causes (other than the medicine) that solely could have caused the improvement? (e.g., known course of disease, other forms of treatment and other clinically relevant intervention)		No		0
9	Was the health improvement confirmed by any objective evidence?		Yes		+2
10	Did repeat dosing, if conducted, create similar clinical improvement?		Yes		+2

Total Score:9

DISCUSSION AND CONCLUSION

After thorough investigation and examination of the case, all the symptoms helped me to form totality of symptoms. Many treatment options are available for warts. Some of the treatments are quite complex and have a number of side effects. Here in this case, a presentation of Verruca vulgaris wart has been successfully cured with ultra-diluted homoeopathic medicines, Causticum 200, and medicine selection has been confirmed by the reportorial analysis in Repertory of the Homeopathic Materia Medica by J. T. Kent, through Synthesis 9.1. It is true that the exact mechanism of action is still unknown, but that does not interfere with the acceptance of homeopathy among the patients. In developing countries like India, disease complications are also associated with an escalation in the cost of treatment, where homeopathy can play a crucial role in cutting down on the cost of treatment as well. During the course of treatment, I have not used any external medicine as Master Hahnemann stated in aphorism 194 of Organon of medicine^[10]. Disappearance of the wart was observed which proved the positive effect of constitutional prescription in homoeopathy. Non recurrence of symptoms after discontinuation of medicine was highly appreciative. The Modified Naranjo Criteria was applied for the assessment of causal attribution of changes in the patient's clinical state from the therapeutic intervention [11] The patient's total score was 9 based on the Modified Naranjo Criteria score, it can be concluded that there is definite relation between the treatment and the clinical improvement in the patient. [Definite:≥9, probable: 5-8, possible;1-4 and doubtful ≤0]. (Table-3)This case study has proven over and again the strength of Individualised homoeopathic Prescription. However, this is a single case report and further larger studies with different study designs and large sample sizes are required for determining the efficacy of homoeopathic treatment in such cases.

LIMITATION OF STUDY:

As it is a single-case report. In the future, case series can be recorded and published to establish the effectiveness of individualized homeopathic medicine in Common warts (verruca vulgaris).

DECLARATION OF PATIENT CONSENT:

The authors certify that they have obtained all appropriate patient consent for treatment

and publication of images without disclosing the identity of patient.

REFERENCES:

- 1. Khanna N. Illustrated Synopsis of Dermatology and Sexually Transmitted Diseases. 4th ed. Amsterdam, Netherlands: Elsevier, 2011.
- 2. Kirnbauer R, Lenz P, Okun MM. Human Papillomavirus. In: Bolognia J, Jorizzo J, Rapini R, eds. Dermatology. 1st ed. London: Mosby, 2003: 1217–1233.
- 3. Sterling management of cutaneous warts. Br J Dermatol, 2001; 144: 4-11.
- 4. Sarkar BK. Organon of Medicine by Samuel Hahnemann with Introduction and Commentary on Text. Kolkata: M. Bhattacharya and Co. (P) Ltd.; 1980; 408.
- 5. Roberts, H., 2005. The principles and art of cure by homoeopathy. 3rd ed. New Delhi: B. Jain Publishers (P) Ltd.
- 6. Banerjea, S., 2006. Miasmatic Prescribing. 2nd ed. New Delhi: B. Jain Publishers (P) Ltd., pp.178, 179.
- 7. Patel RP. Chronic Miasms in Homoeopathy and Their Cure with Classification of their Rubrics/Symptoms in Dr Kent's Repertory. Indian edition. New Delhi: Indian Books and Periodicals Publishers; 1996.
- 8. Subrata Kumar Banerjea. Miasmatic Diagnosis, Practical tips with Clinical Comparisons, Revised Edition, B. Jain Publishers Pvt. Ltd, New Delhi, 2003, p.g.no. 122
- 9. Lamba CD, Gupta VK, van Haselen R, Rutten L, Mahajan N, Molla AM, Singhal R. Evaluation of the Modified Naranjo Criteria for assessing causal attribution of clinical outcome to homeopathic intervention as presented in case reports. Homeopathy. 2020 Nov 1;109(4):191-7. URL doi:10.1055/s-0040-170125. [last accessed on 2021 April 01].
- 10. Hahnemann S. Organon of medicine. 5th & 6th ed. New Delhi: B. Jain Publishers (P) Ltd; Reprint 2001.
- 11. VanHaselen RA. Homeopathic clinical case reports: development of a supplement (HOM-CASE) to the CARE clinical case reporting guideline. Complement Ther Med 2016,78–85

Conflict of interest: Author declares that there is no conflict of interest.

Guarantor: Corresponding author is guarantor of this article and its contents.

Source of support: None