

IJAYUSH

International Journal of AYUSH AYURVEDA, YOGA, UNANI, SIDDHA AND HOMEOPATHY http://internationaljournal.org.in/journal/index.php/ijayush/ International Journal Panacea Research library ISSN: 2349 7025

Original Research Article

Volume 11 Issue 3

May-June 2022

HOMOEOPATHIC TREATMENT OF CONTACT DERMATITIS: A CASE REPORT

Dr. Neeta Sharma¹, *Dr. Yashasvi Shakdvipiya², Dr. Deeksha Agrhari³, Dr. Sandhya Goyal³, Dr. Dimple Sen⁴

¹Asst. Professor, Department Of Surgery, Dr. M.P.K. Homoeopathic Medical College, Hospital & Research Centre, Saipura, Jaipur.

²Associate Professor, Department Of Repertory, Dr. MPK Homoeopathic Medical College

Hospital & Research Centre (Under Homoeopathy University), Saipura, Sanganer, Jaipur.

³MD Scholar, Department Of Repertory, Dr. MPK Homoeopathic Medical College Hospital & Research Centre, Homoeopathy University, Saipura, Jaipur

⁴Intern, Dr. MPK Homoeopathic Medical College Hospital & Research Centre (Under Homoeopathy University), Saipura, Sanganer, Jaipur.

Corresponding author's Email ID: yashasvi119@gmail.com

ABSTRACT

Contact dermatitis is frequently occurring medical condition. Contact dermatitis is polymorphic inflammation of the skin. It is commonly related to occupation and occupational exposure can be presented to a primary cause or contributory element¹. A case of 29 years old female patient having a diagnosis of contact dermatitis , presented with the complaint of intense itching and dryness of both hands with bleeding on scratching. After analyzing the totality of symptoms and modalities then Tuberculinum was prescribed in this case and suggesting the homoeopathic treatment in such cases.

INTRODUCTION

Dermatitis is a word used to describe several skin irritations and rashes caused by genetics, an over active immune system, injections, allergies, irritating substance and more. It has many causes and forms and usually involves itchy, dry skin or a rash. Dermatitis is a general term for conditions that cause inflammation of the skin. The rashes range from mild to severe & can cause a variety of problems depending on their cause. Itchiness and redness is commonly the first sign of dermatitis.²

ATOPIC DERMATITIS-Atopic dermatitis is the cutaneous expression of the atopic state, characterized by a family history of asthma, allergic rhinitis or eczema. The prevalence of atopic dermatitis is increasing worldwide.¹

The rash of atopic dermatitis consists of red, elevated, scaly and often excoriate and oozing plaques .Scratching and rubbing act as triggers that cause flares, spread the skin disease, and account for papular eruptions.⁴

CONTACT DERMATITIS-Contact dermatitis is an inflammatory skin process caused by an exogenous agent or agents that directly or indirectly injure the skin. It results from a complex interaction between external substances or contactants, and the skin. The clinical lesion of contact dermatitis may be acute (wet and edematous) or chronic (dry, thickened and scaly).⁴

Endogenous	Exogenous	
Atopic Dermatitis	Diaper Dermatitis	
Seborrhoeic Dermatitis	Irritant Contact Dermatitis	
Statis Dermatitis	Allergic Contact Dermatitis	
Juvenile Plantar Dermatitis	Infectious Eczematoid Dermatitis	
Pityriasis alba		

CLASSIFICATION OF DERMATITIS3:-

SYMPTOMS⁴

Each type of dermatitis tends to occur on a different part of your body. Signs and symptoms may include:

- Itchiness(pruritus)
- Dryskin
- 2 Rash on swollen skin that varies in color depending on your skincolor
- Image: Blisters, perhaps with oozing and crusting
- I Flaking skin(dandruff)
- I Thickenedskin
- Bumps in hairfollicles

DIFFERENTIAL DIAGNOSIS⁴

- 2 Psoriasis
- Molluscumdermatitis
- Interport Tineacorport
- Dermatomyositis

Case History on 30-11-2020

A female aged 29 years was presented with complaint of dry scaly patches on both hands with intense itching, burning & bleeding after scratching and cuts on fingers since 1 year. Modalities : < scratching, at night, after applying water, at 1-2 pm and

>by stove's heat

Associated complaints: Motion sickness tendency of vomiting while riding in acar.

Perspiration- Scanty Thermal reaction -chilly

Mental generals:

- I Likes to travel alot
- Desire to bealone

Justification of selection of remedy- Tuberculinum 1 M was selected on the basis of reportorial analysis, done by Complete Repertory and totality of symptoms. Tuberculinum covers mental symptoms and marked modalities.

Repertory sheet:-5,6

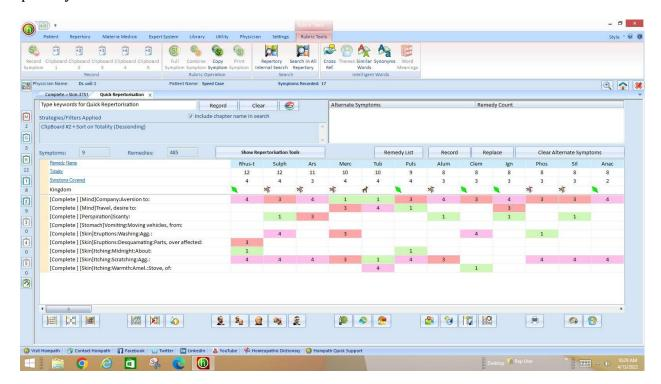



Picture: before treatment

FOLLOW UP:

Date	Symptoms	Prescription
30-11-2020	dry scaly eruptions on both hands on palms and dorsum side, marked itching andburning	R _X Tuberculinm1M /1dose/stat followed by placebo 30/TDS for 7 days.
07-12-2020	Irching and burning present slightrelief <night, water<br="">>stove heat</night,>	R _x placebo 30/TDS for 14 days
04-01-2021	ItchingpersistentandhairfallComplainofdryeruption > ++	R _X Placebo 30 BD for 14 days
18-01-2021	Intense itching	R _X Placebo 30/BD/ 14 days
	Cuts on palms of hands, itching on fingers, blood oozes out from the cuts >stove heat <night< td=""><td>R_X Placebo 30 /TDS For 14 days</td></night<>	R _X Placebo 30 /TDS For 14 days
15-02-2021	Symptoms better, Depression in nails	R _X Placebo30/ BD/ 14 days
01-03-2021	complainte	R _X Placebo 30/ BD/14 days
		R _X Placebo 30/BD for 14 days

14



Picture: after treatment

DISCUSSION AND CONCLUSION

In this case Tuberculinum 1M was prescribed and with single dose it not only removed symptoms but also improved condition of skin and nails. The case report not only reflects the efficiency and creditability of Tuberculinum as an effective and potent treatment of CD but also paves way for repertory as an indispensable tool which can lead to a similimum or partially similar medicine.

The case report has proved to be a classical cure i.e., the highest ideal of cure which is rapid, gentle and permanent restoration of the health, or removal and annihilation of the disease in its whole extent, in the shortest, most reliable, and most harmless way, on easily comprehensible principles. The patient improved on all pathological parameters. ^{7,8,9}

REFERENCES:

- Kasper D, Fauci A, Hauser S, Longo D, Jameson J, Loscalzo J. Harrison's Principles of Internal Medicine. 18th ed. New York: McGraw-Hill Professional Publishing;2015;p-396.
- 2. Master FJ.Diseases of the Skin.Delhi:B.Jainpub;1995;p-214-16,219.
- 3. Munjal Y. API textbook of medicine. 10th ed. Mumbai: The Association of

Physician; 2015.

- 4. Khanna N. Illustrated Synopsis of Dermatology and Sexually transmitted diseases.4th ed. New Delhi.ElsevierPublication;2015.p-95.
- 5. Zandvoort RV. Complete repertory. 2017. Available from <u>www.homoeobook.com/complete</u>.
- Hompath (Computer Software). Hompath WildFire Ultimate Lan Version. Mumbai:2016.